

08/01/2026

Shivansh
6 years / male

Diag: Large OS-ASD / PAA.

Ab.

- Early stage dense Closure

ECHO

- Large OS-ASD
16mm X 12mm
- Dilated RA/RV
- PAA
- Good Biventricular function


Dr. Deepak Thakur

MBBS, DNB (Paediatric), FNB (Paediatrics Cardiology)
Senior Consultant - Paediatric & Fetal Cardiology
Fortis Hospital, Manesar, Gurugram
Plot No. P2, Sector-5, IMT Manesar,
Gurugram-122052, Haryana
Regn. No. HMC-015033



DR. DARSHAN HOSPITAL & SURGICAL CENTER

A Unit of RPS Medicentre Pvt. Ltd.

॥ स्वास्थ्यं सर्वार्थसाधनम् ॥

📍 Near Anand Clinic, Shobhapur Bye Pass, MEERUT

📞 9937209500, 9997342787

☎ +91-94106-36464 | Dr.darshan.hospital@gmail.com



8/1/26

Shivansh

byear/male

Chief

• Large ODS. 16mm x 12mm

• Dilated RAPV

• PAH

• ~~best~~ Diverticulae

Dis. large ODS /
PAH

Am

Early stage disease

closure



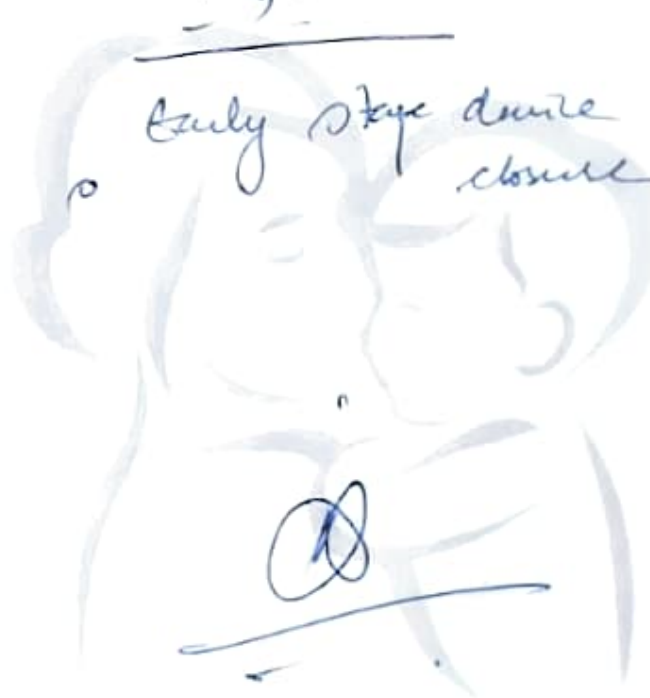

Dr

TIMING

SUN-WED 11.30

FRI- 11-30

EMERGENCY 24X7

NOT FOR MEDICO LEGAL PURPOSE